## **RESEARCH ARTICLE**

# Clinical and radiological outcomes of the multilevel Ponte osteotomy with posterior selective segmental pedicle screw constructs to treat adolescent thoracic idiopathic scoliosis

Jing Feng<sup>†</sup>, Juan Zhou<sup>†</sup>, Mi Huang, Ping Xia<sup>\*</sup> and Wei Liu<sup>\*</sup>

## Abstract

**Background:** To compare the clinical and radiological outcomes of the surgical correction of Lenke type 1 to 4 scoliosis by using a multilevel Ponte osteotomy procedure with posterior selective segmental pedicle screw constructs or posterior release and selective segmental pedicle screw constructs only in patients with adolescent thoracic idiopathic scoliosis.

**Methods:** Retrospective analysis of 65 patients, 32 treated with the multilevel Ponte procedure (Group A) and 33 with posterior soft tissue release only (Group B). The groups were compared with regard to the change in spinal alignment from preoperative to postoperative assessment and over the follow-up period.

**Results:** A correction rate of the main thoracic curve of  $63.9 \pm 4.5\%$  was obtained for group A and  $65.2 \pm 2.4\%$  for group B (P = 0.17). However, the Cincinnati correction index was greater for group A ( $1.8 \pm 0.3$ ) than that for group B ( $1.4 \pm 0.2$ , P < 0.001), with a smaller change in angle over the period from 1 week postoperatively to the 2-year follow-up (P < 0.05). The operative time, volume of blood loss, and volume of transfusion were greater for group A than for group B (P < 0.05).

**Conclusion:** The multilevel Ponte osteotomy procedure, with posterior selective segmental pedicle screw constructs, improves the Cincinnati correction index and restores the thoracic kyphosis in patients with adolescent thoracic idiopathic scoliosis.

Keywords: Ponte osteotomy, Selective segmental pedicle screw, Adolescent thoracic idiopathic scoliosis

## Background

Idiopathic scoliosis is one of the most common types of spinal scoliotic deformity. Of unknown etiology, idiopathic scoliosis usually develops in adolescents and, as such, is generally referred to as adolescent idiopathic scoliosis (AIS). The main goal of the surgical treatment of AIS is to correct the spinal deformity, restore the coronal and sagittal balance of the spine, prevent malformations and progression, and improve appearance and

\* Correspondence: xiapingfm@126.com; 845030601@qq.com

<sup>+</sup>Jing Feng and Juan Zhou contributed equally to this work.

Department of Orthopaedics, First Hospital of Wuhan, No. 215 Zhongshan Road, Wuhan 430022, China

cardiopulmonary function. In recent years, the Ponte osteotomy procedure has been increasingly used as a corrective approach for AIS, although there is controversy around the clinical effectiveness of this procedure. Samdani et al. [1] evaluated the outcomes of the surgical correction of Lenke type 1A and 1B curvatures using pedicle screws, with or without a Ponte osteotomy, among 191 patients with AIS. Based on their findings, these authors concluded that the Ponte osteotomy procedure improves the correction of the structural deformity of the stiff and lordotic curves along all three anatomical planes. In a similar manner, Shah et al. [2] proposed that a Ponte osteotomy could significantly

© The Author(s). 2018 **Open Access** This article is distributed under the terms of the Creative Commons Attribution 4.0 International License (http://creativecommons.org/licenses/by/4.0/), which permits unrestricted use, distribution, and reproduction in any medium, provided you give appropriate credit to the original author(s) and the source, provide a link to the Creative Commons license, and indicate if changes were made. The Creative Commons Public Domain Dedication waiver (http://creativecommons.org/publicdomain/zero/1.0/) applies to the data made available in this article, unless otherwise stated.







improve the radiographic parameters of the coronal and sagittal balance of AIS. In contrast, in a small cohort study, Halanski et al. [3] reported that the Ponte osteotomy did not significantly improve the coronal and sagittal alignment of the thoracic curve, while prolonging operative time and increasing the volume of bleeding. To address existing controversy regarding the role of Ponte osteotomy in the correction of AIS, we undertook a retrospective analysis to compare the clinical and radiographic outcomes of surgical correction of Lenke type 1–4 curves using multilevel Ponte osteotomies combined with posterior selective segmental pedicle screw constructs or posterior release and selective segmental pedicle screw constructs only.

## Materials and methods

## Patient selection

The patients were retrospectively identified from our surgical database using the following inclusion criteria: Lenke type 1 to 4 scoliosis, based on preoperative imaging (radiographs, computed tomography, and magnetic resonance); corrective surgery using either the multilevel Ponte osteotomy procedure combined with posterior selective segmental pedicle screw constructs or posterior selective segmental pedicle screw constructs only; and availability of complete clinical data throughout the follow-up period. Sixty-five patients met the inclusion criteria and were enrolled in the study. Among these, 32 had been treated using multilevel Ponte osteotomy (group A) and 33 using soft tissue release only (group B).

Group A included 10 males and 22 females, 13 to 18 years of age (mean,  $15.1 \pm 1.9$  years), with a disease course of 2–6 years (mean,  $3.5 \pm 1.1$  years) and a Risser sign of  $3.3 \pm 0.9$ . After corrective surgery, thoracic kyphosis was decreased in 11 cases, within normal limits in 18 cases and increased in 3 cases. All patients were followed-up, on average, for 24.2 months (range, 18– 30 months).

Group B included 10 males and 23 females, 13 to 19 years of age (mean,  $15.7 \pm 1.9$  years), with a disease course of 2–6 years (mean,  $3.3 \pm 1.3$  years) and a Risser sign of  $3.1 \pm 1.0$ . Thoracic kyphosis was decreased in 11 cases, normal in 19 cases, and increased in 4 cases. All patients were followed-up, on average, for 23.9 months (range, 18–30 months). Prior to surgery, full-length spinal radiographs (standing anterior-posterior and lateral views), computed tomography (CT) and magnetic resonance (MR) images of the spinal region of interest for correction, echocardiography, B-mode ultrasonography of the urinary system, and pulmonary function testing were routinely obtained. No evidence of pathology or structural abnormalities of the spinal canal and neural structures were identified in any patient, and all patients had unremarkable assessments of the cardiorespiratory, urinary, and renal systems.

The distribution of sex, age, disease course, Risser sign, number of segments fused, postoperative coronal Cobb angle, and thoracic kyphosis were comparable between the two groups (P > 0.05; Table 1).

## Surgical procedure

For group A, after administration of general anesthesia and intubation, the patients were placed in the prone position with the abdomen suspended. A midline posterior incision was performed to expose the posterior structures of the spine. Subperiostial tissues were dissected to expose the laminae, articular processes, and transverse processes. A pedicle screw was manually inserted into the appropriate vertebrae based on the flexibility of the scoliosis and the number of interval vertebrae: upper vertebral body of the top vertebra of the scoliosis and the adjacent stable vertebra or between the two top vertebrae of the scoliosis and the adjacent stable vertebra. A C-arm was used to visualize the length of penetration and location of the pedicle screw.

We subsequently proceeded with the release of the posterior structures of the spine using a rongeur to remove the spinous processes, interspinous ligaments, and supraspinous ligaments along the root. The yellow ligament was also completely removed using a gun-like rongeur up to the anterior surface of the facet joints. Subsequently, the facet joints and inferior articular processes were completely resected bilaterally until the intervertebral opening was completely open to retain the integrity of the pedicle. We also resected the edge of the upper and lower lamina to achieve a uniform width of the lamina window. A Ponte osteotomy was then performed at each segment of the thoracic curvature. The spinal rod, which had been prebent according to the degree of curvature of the scoliosis and the sagittal

**Table 1** Basic information of patients in two groups

			1	5 1				
		Patients (F)	Age	Course of disease	Risser	Percentage flexibility (%)	Pinning density	Fused segments
A	32	22	$16.1 \pm 1.9$	3.5 ± 1.1	3.3 ± 0.9	34.7 ± 7.9	66.1 ± 7.7	10.3 ± 2.0
В	33	23	$15.7 \pm 1.9$	3.3 ± 1.3	3.1 ± 1.0	47.5 ± 6.8	$66.4 \pm 7.3$	9.6 ± 2.3
		$\times^2 = 0.007$	t = 0.703	<i>t</i> = 0.766	t = 0.830	t = -6.998	t = -0.128	<i>t</i> = 1.416
		P = 0.934	P = 0.484	P = 0.447	<i>P</i> = 0.410	P = 0.000	P = 0.898	P = 0.162

Page 3 of 7

physiological curve, was placed on the concave side of the thoracic curve, with the length and orientation adjusted to achieve appropriate distraction up to the top vertebra. A second spinal rod was then inserted on the convex side and tightened. After adequate correction of the spinal alignment was confirmed, the surgical field was rinsed using a flushing gun. The cortical bone of the posterior laminae was then grounded and treated with a mixture of autogenic and allogeneic bone. A drainage tube was placed in situ, and the incision was closed. All surgeries were performed under monitoring of the spinal cord function, and only autologous blood transfusion was used, as needed.

For group B, the same surgical procedure as for group A was performed, with the exception that the interspinal and intertransverse ligaments and joint capsules were completely resected by cauterization and using a rongeur, but without performing a posterior column osteotomy.

## Outcome measures

The following intraoperative variables were recorded for analysis: operative time, volume of blood loss, units of blood transfused, and surgery-related complications. Full-length spinal radiographs (standing anterior-posterior, lateral, and bending views) were obtained preoperatively to evaluate the degree of deformity and stiffness. The radiographs were repeated at the time of postoperative discharge and at each follow-up for comparison to preoperative values. The Cobb method was used to measure the coronal Cobb angle of the thoracic curve, with the sagittal Cobb angle used to measure the thoracic kyphosis, from the superior endplate of T5 to the inferior endplate of T12. The rate of correction was calculated as follows: preoperative Cobb angle-postoperative Cobb angle)/preoperative Cobb angle × 100%. The Cincinnati correction index (CCI) was calculated as follows: postoperative correction degree-preoperative Cobb angle in standing position/preoperative convex Cobb angle in the supine position with lateral bending-preoperative Cobb angle **[4**].

## Statistical methods

All statistical analyses were performed using SPSS (version 19.0). The means  $\pm$  standard deviation was calculated for all variables, with between-group differences

evaluated using an independent sample t test or chi-squared test as appropriate for the date type. A P value < 0.05 was considered statistically significant.

## Results

## Surgical outcomes

All procedures were performed by the same surgeon. The operative variables are reported in Table 2 and summarized as follows. All operative variables were greater for group A than for group B (P < 0.05): operative time, 243 ± 12 min versus 196 ± 10 min; intraoperative volume of blood loss, 952 ± 124 ml versus 772 ± 65 ml; and intraoperative blood transfusion, 837 ± 289 ml versus 610 ± 160 ml. With regard to surgery-related complications, there was one incidence of hemopneumothorax in group A, with two cases of superficial tissue infection in group B. These complications improved with symptomatic and supportive treatments. There was no incidence of neurological injury or failure of the internal fixation in our case series.

## Spinal correction: coronal plane

The coronal plane Cobb angles are reported in Table 3. The preoperative and postoperative coronal Cobb angles were comparable for both groups, with equivalent curve correction achieved,  $63.9 \pm 4.5\%$  for group A and  $65.2 \pm 2.4\%$  for group B (t = -1.383, P = 0.170). The postoperative CCI was greater for group A ( $1.8 \pm 0.3$ ) than for group B ( $1.4 \pm 0.2$ ); this between-group difference was significant (t = 6.504, P < 0.001). The coronal plane Cobb angle was comparable between the two groups at the last follow-up,  $21.1^{\circ} \pm 1.5^{\circ}$  for group A and  $21.4^{\circ} \pm 2.9^{\circ}$  for group B (t = -0.526, P = 0.062).

## Spinal correction: sagittal plane

The Cobb angles for the thoracic kyphosis (T5–T12) are reported in Table 4. The patients in both groups were classified based on the postoperative thoracic kyphosis angle as follows: increased thoracic kyphosis (>40°), normal thoracic kyphosis (10°~40°), and decreased thoracic kyphosis (<10°). A greater rate of correction of the thoracic kyphosis was achieved in group A than that in group B (P < 0.05). A typical case for both procedures is shown in Figs. 1 and 2.

Table 2 Intraoperative and postoperative complications of the two groups

Group	Operation time	The amount of bleeding	Blood transfusion	Complication
A	(243 ± 12) min	(952 ± 124) ml	(837 ± 289) ml	1 (3.1%)
В	(196±10) min	(772 ± 65) ml	(610±160) ml	2 (6.1%)
	<i>t</i> = 17.525	<i>t</i> = 7.314	t = 3.895	$x^2 = 0.289$
	<i>P</i> = 0.000	P = 0.000	<i>P</i> = 0.000	P = 0.591

Cobb angel	Standing position (pre)	Bending (pre)	Standing position (post)	Correction rate	CCI	Standing position	
Ā	57.6° ± 10.3°	$36.8^{\circ} \pm 7.4^{\circ}$	19.9°±1.6°	(63.9 ± 4.5)%	$1.8 \pm 0.3$	21.1° ± 1.5°	
В	56.1° ± 8.9°	$29.4^{\circ} \pm 6.3^{\circ}$	19.6° ± 2.9°	(65.2 ± 2.4)%	$1.4 \pm 0.2$	21.4° ± 2.9°	
t	0.632	4.382	0.359	- 1.383	6.504	- 0.526	
Р	0.530	0.000	0.720	0.170	0.000	0.062	

Table 3 Comparison of the Cobb angles of coronal major thoracic curve of patience in two groups before, after the surgery, and at the last follow-up

## Discussion

## Application of selective segmental pedicle screw constructs for the treatment of AIS

Increasingly, pedicle screw fixation is used for correcting spinal alignment in young patients with AIS. Pedicle screws can reduce stress concentration and improve the coronal and sagittal balance of the spinal alignment, which lowers the risk of distraction, compression, movement, and rotation of the spinal rod implants and reduces the postoperative crankshaft phenomenon [5, 6]. However, the placement of pedicle screws increases the risk of spinal cord injury, especially at the superior spinal levels of the thoracic spine. Moreover, the cost of pedicle screws will inevitably increase patient medical expenses, which is opposed to the existing level of medical care coverage and national initiatives of China. Therefore, for patients with flexible AIS, selective segmental pedicle screw fixation can achieve comparable results at a lower cost. In our study group, for all 65 patients, the flexibility of the scoliotic curve was > 30%, and therefore, segmental pedicle screw fixation was used, without incidence of pedicle rupture, pulled or broken nails or rods, or spinal cord injury. We achieved a correction rate of > 63%, which is similar to the rate previously reported for full-segment pedicle screw fixation [7, 8].

## Effect of multilevel Ponte osteotomy for correction of the coronal plane alignment

The Ponte osteotomy technique includes the release of the intervertebral bony structure of the posterior column. The technique was first described by Alberto Ponte in 1984 and used for the surgical treatment of Scheuermann's disease, with complete resection of the spinous ligaments, interspinous ligaments, and the yellow ligament, as well as the complete resection of the spinous processes, the lower articular process of the upper vertebral body, and the upper articular process of the lower vertebral body to completely open the intervertebral foramen [9]. The multilevel Ponte osteotomy procedure is used between continuous multiple segments of the posterior column, with the posterior release of the scoliosis improving the flexibility of the spine, which is more conducive to the correction of coronal plane alignment. However, the efficacy of surgical effectiveness remains controversial. Halanski et al. [3] argue that the multilevel Ponte osteotomy procedure does not improve the correction rate of

Table 4 Comparison of the sagittal thoracic kyphotic of patients in different groups before, after the surgery and at the last followup

Group/thoracic lordosis angle	п	Preoperative	Postoperative	Last follow-up	Correction angle
Hyper group					
А	3	$45.3^{\circ} \pm 5.5^{\circ}$	$27.0^{\circ} \pm 2.0^{\circ}$	25.7°±1.5°	18.3° ± 2.5°
В	4	$43.0^{\circ} \pm 1.4^{\circ}$	$30.5^{\circ} \pm 1.3^{\circ}$	$30.3 \pm 1.0^{\circ}$	12.5° ± 1.3°
t		1.740	- 2.842	- 4.927	4.063 s
Р		0.098	0.036	0.004	0.010
Normal group					
A	18	$21.3^{\circ} \pm 6.7^{\circ}$	$28.4^{\circ} \pm 4.6^{\circ}$	$27.3^{\circ} \pm 4.4^{\circ}$	$-7.1^{\circ} \pm 10.3^{\circ}$
В	19	$23.7^{\circ} \pm 5.5^{\circ}$	$24.4^{\circ} \pm 6.2^{\circ}$	$23.6^{\circ} \pm 6.3^{\circ}$	$-0.7^{\circ}\pm4.6^{\circ}$
t		- 1.163	2.246	2.089	- 2.413
Р		0.253	0.031	0.044	0.024
Hypo group					
A	11	$7.3^{\circ} \pm 1.9^{\circ}$	$18.4^{\circ} \pm 3.2^{\circ}$	17.5°±3.2°	$-11.1^{\circ} \pm 2.9^{\circ}$
В	11	$8.0^{\circ} \pm 1.4^{\circ}$	11.5° ± 2.4°	10.9° ± 2.5°	$-3.5^{\circ} \pm 2.2^{\circ}$
t		- 1.000	5.706	5.302	- 6.877
P		0.329	0.000	0.000	0.000

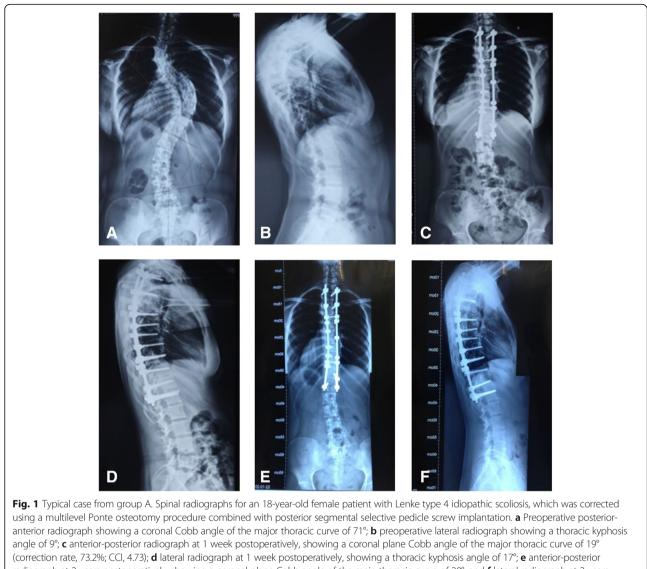

radiograph at 2 years postoperatively, showing a coronal plane Cobb angle of the main thoracic curve of 20°; and **f** lateral radiograph at 2 years postoperatively, showing a thoracic kyphosis angle of 18°

coronal spinal alignment in idiopathic scoliosis. In contrast, Shah et al. [2] demonstrated that the Ponte osteotomy procedure significantly improves both coronal and sagittal plane alignment in patients with juvenile idiopathic thoracic scoliosis. These studies, however, did not consider the effects of differences in preoperative spinal flexibility on postoperative outcomes.

## AIS 窗体顶端

AIS is a complex spinal deformity for which postoperative correction outcomes can be influenced by multiple factors, including the degree of preoperative flexibility of the spine, the density of the bone in which the nails are implanted, the degree of intraoperative soft tissue release, and the position of stable vertebra. These modifying factors need to be controlled when comparing the outcomes of different procedures. To control the preoperative flexibility of the spine prior to correction, we used the CCI [4] to specifically evaluate the effect of the multilevel Ponte osteotomy procedure. We demonstrate the sensitivity of the CCI in our study, compared to using only the Cobb angle. Specifically, while the correction rate based on the Cobb angle was equivalent for groups A and B (P = 0.170), the CCI was significantly greater for group A than for B (P < 0.001), demonstrating the orthopedic superiority of the Ponte osteotomy procedure compared to the posterior release of soft tissues only. For patients with poor flexibility in group A, the Ponte osteotomy was performed at each segment of the structural main thoracic curve, and a wider posterior release was performed. This procedure improved the intraoperative flexibility of the spine, allowing us to obtain a

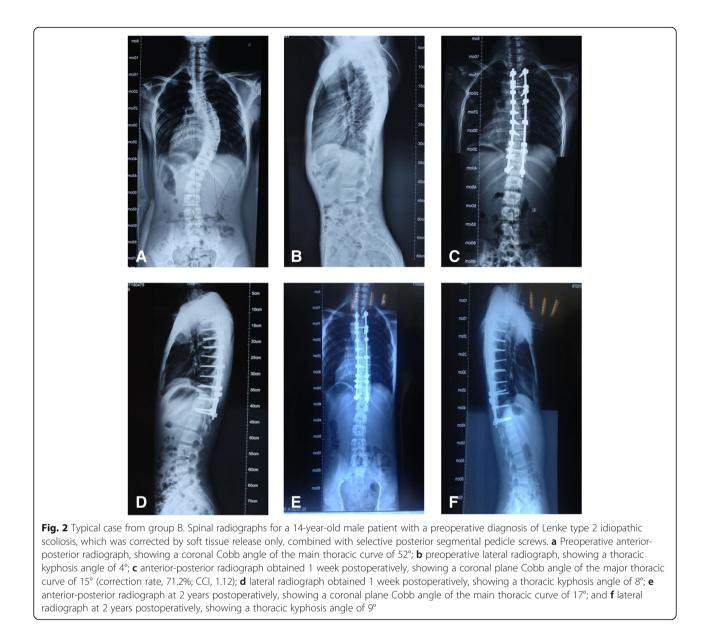

correction rate of the Cobb angle that was comparable to that of group B, and improved the CCI.

## Effect of multilevel Ponte osteotomy for the correction of the sagittal plane alignment

Many patients with AIS have inadequate native thoracic kyphosis or even show lordosis of the thoracic spine. Therefore, one of the aims of AIS treatment is to obtain physiological kyphosis. The correction of physiological kyphosis is influenced by many factors during orthopedic surgery. Cidambi [9] et al. considered that prebending of the spinal rod applied to the concave side favors a greater correction of thoracic kyphosis and reduces the degree of loss of the correction after surgery. Fletcher et al. [10] also considered that the diameter of the rod can significantly impact the correction of the sagittal alignment of the thoracic spine; a rod with a diameter of < 5.5 mm is associated with a higher risk for the loss of correction of kyphosis postoperatively, as well as being inadequate for the correction of native kyphosis.

The choice of the internal fixation system also has a significant impact on the correction of thoracic kyphosis. Watanabe et al. [11] reported that after correction of the coronal deformity of the AIS through adjustment of the rotation of the spinal segment via a pedicle screw system, it might be difficult to correct thoracic kyphosis. However, the specific effectiveness of the Ponte osteotomy in correcting the sagittal alignment of the spine in patients with AIS is still controversial. In our case series, for patients who had increased thoracic kyphosis, the

Ponte osteotomy was effective in reducing the degree of thoracic kyphosis. Similarly, for patients who had a flat back deformity (thoracic kyphosis of <10°), the Ponte osteotomy procedure was also effective in increasing the degree of thoracic kyphosis. Importantly, for patients in whom the thoracic kyphosis was within normal limits, the Ponte osteotomy procedure was effective in maintaining the physiological thoracic kyphosis after correction of the coronal alignment. Based on our experience, we propose that for the correction of spinal alignment in AIS, the multilevel Ponte osteotomy procedure provides a more effective and wider release of the structures of the posterior column than soft tissue release only, which facilitates the restoration and maintenance of the physiological kyphosis. The correction of thoracic kyphosis can be improved by the use of fully prebent titanium spinal rods, having a diameter > 5.5 cm, combined with the use of traditional distraction technology.

### Disadvantages of multilevel Ponte osteotomy procedure

In our case series, the Ponte osteotomy procedure increased operative time, as well as the volume of blood loss during surgery and the volume of blood needed for transfusion. Therefore, for patients with a poor physical condition or those at a greater risk of hemorrhaging during surgery, care should be taken to determine whether the Ponte osteotomy procedure would provide a distinct advantage over another procedure, including posterior release of the soft tissue only.

## Conclusion

In conclusion, for AIS deformities that have poor flexibility, the multilevel Ponte osteotomy procedure, combined with posterior selective segmental pedicle screw constructs, can provide a correction rate of the coronal and sagittal plane alignment that is comparable to that achieved for flexible AIS spines. The Ponte procedure improves the CCI and maintains the correction of thoracic kyphosis to a greater degree, ensuring the release of posterior tissues alone. However, the Ponte procedure increases operative time and volume of blood loss, issues that must be considered in the selection of the best procedure for a given patient. It is important to acknowledge the intermediate length of our follow-up period and the retrospective nature of our analysis, with large cohort, multicenter, randomized controlled trials to confirm the clinical effectiveness of the Ponte osteotomy procedure over other spinal correction procedures, including the release of the posterior soft tissues only.

#### Acknowledgements

We would like to thank AJE for English language editing and publication support.

#### Funding

This study is supported by grants from the research project of Hubei Province Health and Family Commission (no. WJ2017Z022), the Natural

Science Fund Project of the Hubei Science and Technology Department (nos. 2016CFB666 and 2018CFB695), and the Funded Research Project of Wuhan First Hospital (no. 2017Y09).

#### Availability of data and materials

The datasets used and/or analyzed during the current study are available from the corresponding author on reasonable request.

#### Authors' contributions

JF designed the study, conducted the literature research, carried out the data interpretation, and drafted the manuscript. JZ carried out data acquisition and drafted part of the manuscript. MH contributed to the interpretation of the data and significantly improved the manuscript. PX conducted the literature research. WL was substantially involved in the design of the study and analyzed and interpreted the data. All authors read and approved the final manuscript.

## Ethics approval and consent to participate

The Ethics Committee of the First Hospital of Wuhan reviewed and approved this study, and written informed consent was obtained from the patients for the publication of individual clinical details and accompanying images. The study was conducted according to the ethical principles stated in the Declaration of Helsinki.

#### **Consent for publication**

The participants declare that they agree to publish the data described in the manuscript.

#### **Competing interests**

The authors declare that they have no competing interests.

## **Publisher's Note**

Springer Nature remains neutral with regard to jurisdictional claims in published maps and institutional affiliations.

## Received: 25 May 2018 Accepted: 12 November 2018 Published online: 29 November 2018

#### References

- Samdani AF, Bennett JT, Singla AR, et al. Do Ponte osteotomies enhance correction in adolescent idiopathic scoliosis? An analysis of 191 Lenke 1A and 1B curves. Spine Deform. 2015;3:483–8.
- Shah SA, Dhaeale AA, Oda JE, et al. Ponte osteotomies with pedicle screw instrumentation in the treatment of adolescent idiopathic scoliosis. Spine Deform. 2013;1:196–204.
- Halanski MA, Cassidy JA. Do multilevel Ponte osteotomies in thoracic idiopathic scoliosis surgery improve curve correction and restore thoracic kyphosis? J Spinal Disord Tech. 2013;26:252–5.
- Vora V, Crawford A, Babekhir N, et al. A pedicle screw construct gives an enhanced posterior correction of adolescent idiopathic scoliosis when compared with other constructs: myth or reality. Spine. 2007;32:1869–74.
- Geissele AE, Ogilvie JW, Cohen M, et al. Thoracoplasty for the treatment of rib prominence in thoracic scoliosis. Spine. 1994;19:1636–42.
- Kim YJ, Lenke LG, Cho SK, et al. Comparative analysis of pedicle screw versus hook instrumentation in posterior spinal fusion of adolescent idiopathic scoliosis. Spine. 2004;29:2040–8.
- Li M, Shen Y, Fang X, et al. Coronal and sagittal plane correction in patients with Lenke 1 adolescent idiopathic scoliosis: a comparison of consecutive versus interval pedicle screw placement. J Spinal Disord Tech. 2009;22:251–6.
- Sudo H, Ito M, Abe Y, et al. Surgical treatment of Lenke 1 thoracic adolescent idiopathic scoliosis with maintenance of kyphosis using the simultaneous double-rod rotation technique. Spine. 2014;39:1163–9.
- Cidambi KR, Glaser DA, Bastrom TP, et al. Postoperative changes in spinal rod contour in adolescent idiopathic scoliosis: an in vivo deformation study. Spine. 2012;37:1566–72.
- Fletcher ND, Hopkins J, McClung A, et al. Residual thoracic hypokyphosis after posterior spinal fusion and instrumentation in adolescent idiopathic scoliosis: risk factors and clinical ramifications. Spine. 2012;37:200–6.
- Watanabe K, Nakamura T, Iwanami A, et al. Vertebral derotation in adolescent idiopathic scoliosis causes hypokyphosis of the thoracic spine. BMC Musculoskelet Disord. 2012;13:99.