



# Comparison of one-hole split endoscopic discectomy and microendoscopic discectomy in the treatment of lumbar disk herniation: a one-year retrospective cohort study

Chen Liu<sup>1+</sup>, Wencan Zhang<sup>1+</sup>, Chongyi Wang<sup>2</sup>, Bingtao Hu<sup>2</sup>, Kaibin Wang<sup>2</sup>, Yunze Feng<sup>2</sup>, Le Li<sup>2</sup>, Wanlong Xu<sup>1+</sup> and Haipeng Si<sup>1+</sup>

# Abstract

**Background** We aim to compare and assess the surgical parameters and follow-up information of one-hole split endoscopic discectomy (OSE) and microendoscopic discectomy (MED) in the treatment of LDH.

**Methods** This study included 154 patients with degenerative lumbar disk disease. Sixty-eight patients underwent OSE and 86 patients MED. The VAS score for lower back and lower limb radiation pain, ODI score, modified MacNab score, estimated blood loss (EBL), length of the incision, amount of C-reactive protein, and recurrence and complication rates were examined as indicators for clinical outcomes and adverse events.

**Results** After surgery, the VAS and ODI scores in the two groups significantly decreased. On the third day after surgery, the VAS and ODI scores of the OSE group were significantly better than those of the MED group. The VAS and ODI scores preoperatively and at 1 month, 3 months, 6 months, and 12 months following the procedure did not substantially vary between the two groups. There was less EBL and a shorter incision with OSE than with MED. There was no significant difference in the rate of complications between the two groups.

**Conclusion** Compared with MED, OSE is a new alternative option for LDH that can achieve similar and satisfactory clinical outcomes. Furthermore, OSE has many advantages, including less EBL and a smaller incision. Further clinical studies are needed to confirm the effectiveness of OSE.

**Keywords** One-hole split endoscopic discectomy (OSE), Microendoscopic discectomy (MED), Lumbar disk herniation (LDH), Non-randomized clinical trial, Cohort study

<sup>†</sup>Chen Liu and Wencan Zhang contributed equally to this work.

\*Correspondence: Wanlong Xu xuwanlong20082008@163.com Haipeng Si 18560082571@163.com Full list of author information is available at the end of the article



© The Author(s) 2024. **Open Access** This article is licensed under a Creative Commons Attribution 4.0 International License, which permits use, sharing, adaptation, distribution and reproduction in any medium or format, as long as you give appropriate credit to the original author(s) and the source, provide a link to the Creative Commons licence, and indicate if changes were made. The images or other third party material in this article are included in the article's Creative Commons licence, unless indicated otherwise in a credit line to the material. If material is not included in the article's Creative Commons licence and your intended use is not permitted by statutory regulation or exceeds the permitted use, you will need to obtain permission directly from the copyright holder. To view a copy of this licence, visit http://creativecommons.gr/licenses/by/4.0/. The Creative Commons Public Domain Dedication waiver (http://creativecommons.gr/licenses/by/4.0/. The Creative Commons Public Domain and redit line to the data.

Lumbar disk herniation (LDH) is a common degenerative disease [1]. Since it was first introduced in the 1930s, open discectomy has continued to be the accepted method for treating LDH despite its disadvantages [2]. Currently, traditional open discectomy is being replaced with minimally invasive spine surgeries [3]. To enhance the clinical results and reduce the incidences of sequela and operation-induced trauma, minimally invasive surgery is used [4, 5]. Microendoscopic discectomy (MED) is one of the most popular minimally invasive spinal surgeries that has been used for the treatment of LDH [6, 7]. The advantages of this endoscopic surgery, such as its minimal trauma, rapid recovery, and straightforward procedure, have led to its widespread use in recent years [2, 8].

One-hole split endoscopy (OSE) is a new endoscopic surgery technique first proposed and applied by Professor Tengyue Zhu in 2019 [9, 10]. OSE technology has both working and observation channels, but both are located in the same incision, and each channel can move freely. It separates the single channel of the percutaneous transforaminal endoscopy discectomy(PTED), and integrates the two channels of the unilateral endoscopic technology into one channel. Its advantage is that the surgical working channel is not confined. Therefore, OSE not only has the convenience of PTED but also has the wide field of vision of unilateral biportal endoscopy (UBE) (Fig. 1).

Compared with open discectomy, OSE requires an intervertebral approach, which has been mastered by most spinal surgeons. Thus, OSE has a shorter learning curve for spinal surgeons planning to learn minimally invasive surgery. At present, OSE technology has been used by spinal surgeons to treat LDH in China. However, there is no systematic introduction or evaluation of its clinical efficacy for the treatment of LDH. Moreover, there is no clinical research comparing OSE with MED. The aim of the current retrospective cohort study is to evaluate the therapeutic effect of OSE and compare its efficacy with MED.

This is the first report evaluating the clinical outcomes of OSE for treating LDH. The current research has a positive impact on the promotion and application of OSE, which is a new minimally invasive and alternative treatment option for LDH.

# Methods

#### Patient selection

This study compared the differences in clinical outcomes between OSE and MED during the 1-year follow-up after surgery, including life quality modification, pain control, and patient satisfaction. This was a retrospective control study that was conducted at Qilu Hospital of Shandong University. Between May 2019 and July 2022, we recruited 154 patients who underwent surgery for LDH; 68 consecutive patients underwent OSE by three surgeons, while 86 consecutive patients underwent MED by two surgeons.

# Inclusion and exclusion criteria

The inclusion criteria were as follows: (1) symptoms of sciatica related to LDH, (2) symptoms lasting more than 3 months and ineffective conservative treatment, and (3) symptom-related magnetic resonance (MR) or CT imaging data.

The exclusion criteria were as follows: (1) a history of lumbar surgery, (2) segmental instability (defined as > 3 mm translation or > 5° angulation), (3) comorbid tumorous or infectious conditions, (4) Meyerding grade II or higher spondylolisthesis, and (5) a protruded intervertebral disk with severe calcification that was difficult to remove by endoscopic surgery.

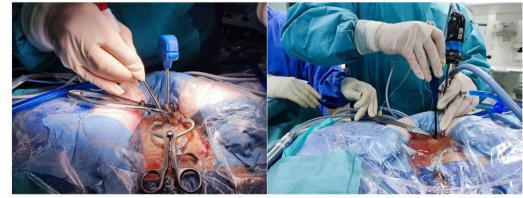

Fig. 1 Intraoperative imaging of OSE technology

#### Ethics and outcome assessment

The institutional review board of Qilu Hospital of Shandong University approved this study (KYLL-202309-31), and all patients submitted written informed consent forms. Data were gathered from the preoperative stage through the first year following surgery. The visual analog scale (VAS) score, modified MacNab score, and Oswestry Disability Index (ODI) score were assessed at 3-day, 1-month, 3-month, 6-month, and 12-month postoperative follow-ups used to measure pain severity, patient satisfaction, and improvement of dysfunction. To assess organ damage three days following surgery, the C-reactive protein (CRP) level was measured. EBL is calculated based on the formula proposed by Gross [11]. The number of days a patient is hospitalized after surgery (including the day of surgery) is used to determine the length of hospital stay. The formula suggested by Gross was used to determine the EBL. All minimally invasive surgical patients are routinely inserted with a drainage tube and urinary tube after surgery. On the second day after surgery, the drainage tube and urinary tube were removed under normal circumstances, and the X-ray, CT, and MRI were rechecked. When there are no abnormalities in the imaging results, the patient was encouraged to walk with wearing a waist circumference when the pain was tolerable. On the third day after surgery, patients can be discharged. After discharge, patients were advised to wear a waist circumference during physical activity. All patients were orally administered non steroidal anti-inflammatory drugs for 2 weeks after surgery. All patients were followed up at 1, 3, 6, and 12 months after surgery.

# Surgical techniques OSE

The patient is lying prone on an arched cushion, which allows the opening of the vertebral lamina and the extending of the ligamentum flavum. The surgeon determines the surgical segment through intraoperative fluoroscopy and performs the surgical procedure by standing on the patient's right side. A skin incision approximately 1.5 cm long was made at the intersection of the inner edge of the pedicle and the intervertebral space, and the endoscope and surgical instruments were inserted through the incision. To create a working space, radiofrequency ablation was used to endoscopically cauterize the soft tissue. Then, the spine layer junction of the target intervertebral region was located, and partial laminotomy was performed using an electric drill to remove the lower edge of the upper vertebral plate and the inner edge of the articular process. The ligamentum flavum was removed with a Kerrison punch and radiofrequency probe, and then the annulus of the bulging intervertebral disk was dissected and exposed. Overgrown epidural arteries were carefully coagulated prior to discectomy to reduce the risk of hemorrhage. Kerrison punches and nucleus pulposus forceps were used to remove the burst fragments. Finally, nerve root decompression and dura mater pulsation were verified, a drain was placed, and the surgical wound was closed.

#### MED

Patients were positioned prone for surgical operations once general anesthesia was administered. C-arm fluoroscopy was used to confirm the target intervertebral space, and a Steinmann pin was inserted into the vertebral lamina at the surgical level. Next, an incision approximately 2 cm long was created at the Steinmann pin, and a series of dilators was used to expand the incision. Finally, a flexible table-mounted arm was used to secure a tubular retractor over the final dilator. In the working channel, a rigid endoscope with a 30° lens was inserted. A visual assistance system was used to perform the discectomy.

#### Statistical analysis

SPSS version 26.0 software was used for statistical analysis. The independent samples t test, chi-square tests, and Mann–Whitney U tests were used for intergroup comparisons; the paired t test was used for intragroup comparisons. Comparisons with values of P < 0.05 were considered statistically significant.

#### Results

# Perioperative demographic parameters

One hundred fifty-four patients met the inclusion criteria, and neither the preoperative demographics nor the clinical features of the OSE (68 cases) and MED (86 cases) groups differed significantly (P > 0.05). The average age of the queue is 42.3 years old, with female patients accounting for 48.1% of the total. The most common types of intervertebral disk herniation are paracentral, with L4/5 and L5/S1 being the most common surgical levels. (Table 1). Typical case: A 34-year-old male underwent with OSE; VAS-back score was 4 points before surgery and 2 points, one point, and one point immediately after surgery, 1 months, and 3 months. VAS-leg score was 6 points before surgery and 2 points, one point, and one point immediately after surgery, 1 months, and 3 months, and 3 months (Fig. 2).

#### **Clinical outcome**

The clinical outcome measurements are shown in Table 2. The surgical time was  $72.6 \pm 11.9$  min in the OSE group and  $75.6 \pm 15.7$  min in the MED group, with no statistically significant difference (P=0.203).

ltem	OSE (n = 68)	MED (n=86)	P value
Age (years)	41.6±10.7	42.9±10.9	0.492
Gender (male/female)	38/30	42/44	0.385
BMI (kg/m <sup>2</sup> )	$22.1 \pm 2.9$	$22.5 \pm 3.5$	0.905
Disease duration (months)	11.8±2.3	$11.2 \pm 2.5$	0.106
Type of disk herniation			
Central	7 (10.3%)	11 (12.7%)	
Paracentral	55 (80.9%)	69 (80.2%)	0.776
Far lateral	6 (8.8%)	6 (7.0%)	
Surgical segment			
L3/4 or higher	5 (7.4%)	11 (12.8%)	
L4/5	41 (60.3%)	44 (51.2%)	0.469
L5/S1	22 (32.4%)	31 (36.0%)	
VAS score			
Back	$5.8 \pm 1.2$	$6.0 \pm 1.9$	0.219
Leg	$7.0 \pm 0.8$	$6.9 \pm 0.9$	0.922
ODI score	66.3±14.6	67.7±12.2	0.539

Continuous data were presented as mean with standard deviation. Categorical variables were presented as numbers with frequencies. *BMI* body mass index. *VAS* visual analog scale, *ODI* Oswestry Disability Index. *OSE* one-hole split endoscopy, *MED* microendoscopic discectomy

The estimated blood loss in the OSE group was  $42.9 \pm 12.2$  mL, significantly lower than  $56.1 \pm 14.1$  in the MED group (*P*<0.001); The hospitalization time was  $3.0 \pm 0.9$  days and  $3.1 \pm 1.1$  days, respectively, with no statistically significant difference (*P*=0.763); The

incision length in the OSE group was  $1.5 \pm 0.3$  cm, significantly lower than the MED group's  $2.0 \pm 0.5$  (*P* < 0.001).

# Pain and life quality modification

There was no significant difference in preoperative VAS scores for the back and legs between the two groups. On the third day after surgery, there were significant differences in VAS back pain scores ( $2.4 \pm 1.0$  in the OSE group and  $3.5 \pm 1.3$  in the MED group; P < 0.001) and VAS leg pain scores ( $2.0 \pm 0.9$  in the OSE group and  $2.4 \pm 1.0$  in the MED group; P = 0.015). At 1 month, 3 months, 6 months, and 12 months after surgery, there was no statistically significant difference in VAS scores between the two groups (P > 0.05) (Table 3; Fig. 3).

The ODI score is shown in Table 4, and the trend of follow-up time is shown in Fig. 4. There was no significant difference in preoperative ODI scores between the OSE group ( $70.5 \pm 11.3$  points) and the MED group ( $68.3 \pm 12.8$  points; P = 0.571). The OSE group showed a significant improvement in ODI scores 3 days after surgery ( $23.4 \pm 7.8$  vs. $26.8 \pm 9.1$ , P = 0.012), and there was no significant difference at other follow-up time points. According to the MacNab standard, the satisfaction rates of the patients in the MED and OSE groups were 88.4% and 91.2%, respectively. There was no statistically significant difference in patient satisfaction between the two groups (P = 0.571; Table 5).

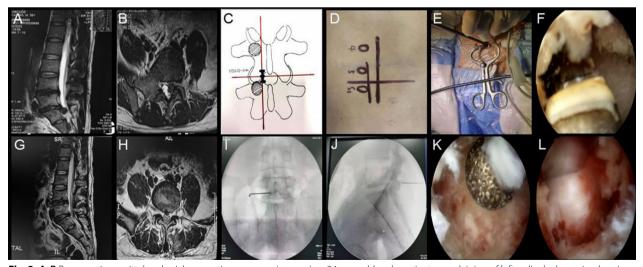

Fig. 2 A, B Preoperative sagittal and axial magnetic resonance images in a 34-year-old male patient complaining of left radicular leg pain, showing L5–S1 disk herniation on the left side. C, D Surgical incision surface localization. E Establishing work channels. F Radiofrequency ablation exposed the lower edge of vertebral lamina and the inner edge of lower articular process. G, H Postoperative sagittal and axial magnetic resonance images made one day after surgery. I, J Kirschner wire anchoring positioning. K: Abrasive drill to thin the upper edge of the vertebral plate. L Removing the herniated intervertebral disk

Table 2 Clinical outcome measurements (OSE vs. MED)

Parameter	OSE (n=68)	MED (n = 86)	P value
Operation time (min)	72.6±11.9	75.6±15.7	0.203
Estimated blood loss (ml)	$182.5 \pm 52.5$	$270.4 \pm 67.6$	< 0.001*
Hospital stay (days)	$3.0 \pm 0.9$	$3.1 \pm 1.1$	0.763
Incision length (cm)	$1.5 \pm 0.3$	$2.0 \pm 0.5$	< 0.001*
CRP (mg/dl)	$2.4\pm0.8$	$2.7 \pm 1.1$	0.09

\*Indicates significant difference. CRP amount of C-reactive protein at 48 h after surgery, OSE one-hole split endoscopy, MED microendoscopic discectomy

#### Postoperative complications

Groups

OSE (back)

There were 5 cases (7.4%) of complications in the OSE group, and 13 cases (15.1%) in the MED group, with no significant difference (P = 0.136). The residual and recurrence rates were similar between the two groups (2.9% and 3.5%, respectively, P = 1.00), with the incidence of transient dysesthesia (2.9% and 5.8%, P=0.465) and wound complications (1.5% and 3.5%, P = 0.630). There was no significant difference in the above parameters. (Table 6).

3 days PO

 $2.4 \pm 1.0$ 

# Table 3 VAS pain scores (back and leg) (OSE vs MED) Preoperative

 $5.8 \pm 1.2$ 

Time point	OSE ( <i>n</i> = 68)	MED ( <i>n</i> = 86)	P value
Preoperative	70.5±11.3	68.3±12.8	0.571
3 days PO	$23.4 \pm 7.8$	$26.8 \pm 9.1$	0.012*
1 month PO	17.7±7.0	18.3±6.1	0.564

 $15.6 \pm 5.4$ 

 $10.0 \pm 6.3$ 

 $5.4 \pm 3.3$ 

Table 4 ODI score (OSE vs. MED)

PO postoperative; \*indicates significant difference. OSE one-hole split endoscopy, MED microendoscopic discectomy

 $14.2 \pm 6.3$ 

 $9.0 \pm 5.7$ 

 $4.5 \pm 3.2$ 

3 month PO

 $1.5 \pm 0.8$ 

## Discussion

3 months PO

6 months PO

1 vear PO

The aim of the present study was to retrospectively compare MED and OSE for LDH. To the best of our knowledge, no previous studies have compared OSE with MED. MED is regarded as one of the standard minimally invasive treatment options and is routinely performed to treat LDH. Therefore, MED was used as a reference to evaluate the efficiency and safety of OSE. Our results demonstrated that compared with MED, OSE is a new alternative treatment option for LDH that can achieve

6 month PO

 $1.0 \pm 0.8$ 

MED (back)	$6.0 \pm 0.9$	$3.5 \pm 1.3$	$1.7 \pm 1.0$	$1.6 \pm 0.9$	$1.1 \pm 0.8$	$0.8 \pm 0.6$
P value	0.219	< 0.001*	0.586	0.785	0.677	0.069
OSE (leg)	$7.0 \pm 0.8$	$2.0 \pm 0.9$	$1.3 \pm 1.1$	$1.2 \pm 0.9$	$0.9 \pm 0.8$	$0.5 \pm 0.6$
MED (leg)	6.9±0.9	$2.4 \pm 1.0$	$1.4 \pm 0.9$	$1.3 \pm 0.6$	$1.0 \pm 0.8$	$0.7 \pm 0.6$
<i>P</i> value	0.922	0.015*	0.206	0.176	0.485	0.058

1 month PO

 $1.6 \pm 0.7$ 

PO postoperative; \*indicates significant difference. VAS visual analog scale, ODI Oswestry Disability Index. OSE one-hole split endoscopy, MED microendoscopic discectomy

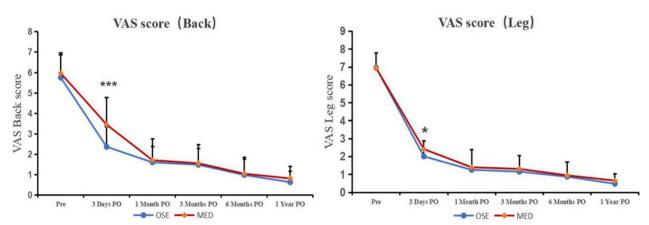

Fig. 3 VAS score with follow-up time points (back and leg). \*indicates significant difference. Significant differences were detected on the VAS back pain score on day 3 postoperatively (2.4  $\pm$  1.0 scores in the OSE group, and 3.5  $\pm$  1.3 scores in the MED group; P < 0.001) and VAS leg pain score  $(2.0 \pm 0.9 \text{ scores in the OSE group, and } 2.4 \pm 1.0 \text{ scores in the MED group; } P = 0.015)$ 

0.065

0.326

0.102

1 year PO

 $0.6 \pm 0.5$ 

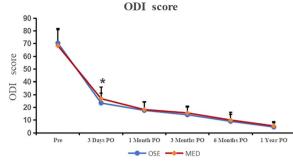

**Fig. 4** ODI score with follow-up time points. \*indicates significant difference. Significantly better ODI scores were detected at 3 days postoperatively in the PTED group  $(23.4 \pm 7.8 \text{ vs. } 26.8 \pm 9.1, P = 0.012)$ 

similar and satisfactory clinical outcomes. Furthermore, OSE has many advantages, including less EBL and a smaller incision.

With the development of endoscopic technology, endoscopic lumbar discectomy has become popular, and the technology has been continuously improved [12, 13]. In recent years, the representative endoscopic techniques mainly include MED, PTED and UBE, which have achieved satisfactory clinical results [14, 15]. However, the common feature of all surgical methods is that the light source and instruments must be operated through fixed channels, which restricts surgeons from choosing a wider surgical field of vision to some extent. Spinal surgeons expect that endoscopy has a wide field of vision and freedom of movement, similar to open surgery, to improve efficiency and reduce trauma and complications. Various endoscopic procedures have advantages and disadvantages [16-21]. MED is similar to open operation in that air medium is used, but blood stains often cause blurred vision. MED and PTED require special instruments in the operation. PTED is performed in a narrow channel, which increases the risk of nerve injury. In the working channel of PTED, the surgical instruments can be moved freely in all directions, and surgeons can accurately point to the target area. UBE has a wide field of vision. However, due to biportal working channels and limitations in device implantation, UBE causes more tissue damage. In addition, multiple entrances and the lack

**Table 6** Postoperative complications (OSE vs MED)

Parameter	OSE (n = 68)	MED (n=86)	P Value
Dural tear	0	2	0.504
Transient dysesthesia	2	5	0.465
Poor wound healing	1	3	0.630
Residue or recurrence	2	3	1.000
Total	5	13	0.136
Reoperation	2	4	0.694

\* Indicates significant difference. OSE one-hole split endoscopy, MED microendoscopic discectomy

of a closed joint space make exchanging and colocating instruments more technically challenging.

Based on the desirability of no fixed channel, one-hole split scope (OSE) not only allows free instrument movement as PTED but also has a wide field of vision as UBE. It allows random switching between water and air media [22, 23]. An incision of approximately 1.5 cm can ensure sufficient water pressure, with the shortest surgical path to the operation area and clear vision.

In the present study, the VAS and ODI scores of the two groups were both significantly improved when compared with those before surgery. At the 3-day follow-up, the improvements in the postoperative back and leg VAS scores and ODI score in the OSE group were significantly better than those in the MED group. These factors can be used to explain this. First, in the MED group, prolonged tubular retraction may cause denervation and ischemia of the paraspinal muscle, thereby leading to muscular atrophy and discomfort after the operation [24]. Second, unlike MED, OSE is performed with continuous irrigation of saltwater, which has certain benefits. For instance, it has been suggested that saline irrigation might lessen the release of inflammatory mediators that lead to postoperative back discomfort [25, 26].

The EBL of the OSE group was significantly lower than that of the MED group. We believe that sufficient water pressure can compress small blood vessels, and lowtemperature physiological saline can also constrict small blood vessels [7, 27]. In addition, the tubular retractor used in MED can only be placed outside the spinal canal,

Table 5 Modified MacNab criteria (OSE vs. MED)

Groups	Cases	Excellent	Good	Fair	Poor	Rate (excellent and good)
OSE	68	38 (55.9%)	24 (35.3%)	5 (7.4%)	1 (1.5%)	62 (91.2%)
MED	86	45 (52.3%)	31 (36.0%)	7 (8.1%)	3 (3.5%)	76 (88.4%)
$\chi^2$ value		0.193	0.009	0.033		0.321
P value		0.660	0.923	0.856	0.630	0.571

which cannot effectively control hemorrhage in the spinal canal [8, 28]. The operation duration of the MED group was longer, but there was no significant difference between the two groups. In the air medium, severe bleeding seriously affects the recognition of the visual field under the microscope and increases the probability of complications such as nerve damage, thereby reducing work efficiency and increasing surgical time [29, 30].

In terms of the incidence of complications, two patients in the MED group exhibited dural tears. One of the patients recovered and was left the hospital after lying in bed and receiving conservative treatment. Another patient had sustained wound nonunion due to cerebrospinal fluid leakage and finally underwent secondary surgery. We believe that the perfusion pressure of saline solution can establish a space between the dura mater and the ligamentum flavum, thus facilitating the biting off of the ligamentum flavum without damaging the dura mater [26]. There were 5 patients with residue or recurrence, 3 in the MED group and 2 in the OSE group, and there was no significant difference between the two groups. We consider that because the tubular retractor is placed outside the spinal canal in MED, incomplete removal of the nucleus pulposus is caused by limited vision. Transitional dysesthesia is more prevalent in the MED group, likely as a result of nerve root traversal and dural sac retraction [25, 31, 32]; additionally, the likelihood of wound problems is greater because of the wider incision needed for the MED approach.

This study had several limitations. First, there were no radiologic results, such as lumbar spine stability or neighboring segment deterioration. Second, a retrospective design was used in the study. Prospective, multicenter trials with larger sample sizes are needed in the future to compare the long-term clinical results of OSE with those of other endoscopic surgeries.

# Conclusion

Compared with MED, OSE is a new alternative treatment option for LDH that can achieve similar and satisfactory clinical outcomes. Furthermore, OSE has many advantages, including less EBL and a smaller incision. Further clinical studies are needed to confirm the effectiveness of OSE.

## Acknowledgements

This research thanks the Shandong Province Natural Science Foundation (No.ZR2023MH285) and China Postdoctoral Science Foundation (No. 2019M652397) and for funding. We thank Key Laboratory of Qingdao in Medicine and Engineering for consultation and instrument availability that supported this work.

#### Author contributions

Wanlong Xu and Haipeng Si envisioned and proposed research ideas and methods. Chen Liu and Wencan Zhang have written the main manuscript

text. Yunze Feng and Le Li have prepared Figures (1-4). Chongyi Wang, Bingtao Hu and Kaibin Wang have been prepared Table(1-6).

#### Declarations

#### **Competing interests**

The authors declare no competing interests.

#### Author details

<sup>1</sup>Department of Orthopedics, Qilu Hospital, Cheeloo College of Medicine, Shandong University, Jinan 250012, Shandong, People's Republic of China. <sup>2</sup>Department of Orthopedics, Qilu Hospital (Qingdao), Shandong University, Qingdao 266035, Shandong, People's Republic of China.

#### Received: 27 October 2023 Accepted: 20 January 2024 Published online: 06 February 2024

#### References

- Geere JH, Swamy GN, Hunter PR, et al. Incidence and risk factors for five-year recurrent disc herniation after primary single-level lumbar discectomy. Bone Joint J. 2023;105-b:315–22.
- Masuda S, Fukasawa T, Takeuchi M, et al. Reoperation rates of microendoscopic discectomy compared with conventional open lumbar discectomy: a large-database study. Clin Orthop Relat Res. 2023;481:145–54.
- Theyse LFH. CORR Insights<sup>®</sup>: reoperation rates of microendoscopic discectomy compared with conventional open lumbar discectomy: a large-database study. Clin Orthop Relat Res. 2023;481:155–6.
- Chen Z, Zhang L, Dong J, et al. Percutaneous transforaminal endoscopic discectomy versus microendoscopic discectomy for lumbar disk herniation: five-year results of a randomized controlled trial. Spine. 2023;48:79–88.
- Gadjradj PS, Rubinstein SM, Peul WC, et al. Full endoscopic versus open discectomy for sciatica: randomised controlled non-inferiority trial. BMJ. 2022;376:e065846.
- Casal-Moro R, Castro-Menéndez M, Hernández-Blanco M, et al. Long-term outcome after microendoscopic diskectomy for lumbar disk herniation: a prospective clinical study with a 5-year follow-up. Neurosurgery. 2011;68:1568–75; discussion 75.
- Tu Z, Li YW, Wang B, et al. Clinical outcome of full-endoscopic interlaminar discectomy for single-level lumbar disc herniation: a minimum of 5-year follow-up. Pain Physician. 2017;20:E425–30.
- Ren C, Qin R, Li Y, et al. Microendoscopic discectomy combined with annular suture versus percutaneous transforaminal endoscopic discectomy for lumbar disc herniation: a prospective observational study. Pain Physician. 2020;23:E713–21.
- Zhang Y, Feng B, Ning H, et al. One-hole split endoscope technique for migrated lumbar disc herniation: a single-centre, retrospective study of a novel technique. J Orthop Surg Res. 2023;18:483.
- Zhang Y, Feng B, Hu P, et al. One-hole split endoscopy technique versus unilateral biportal endoscopy technique for L5–S1 lumbar disk herniation: analysis of clinical and radiologic outcomes. J Orthop Surg Res. 2023;18:668.
- Gross JB. Estimating allowable blood loss: corrected for dilution. Anesthesiology. 1983;58:277–80.
- Kim CW, Phillips F. The history of endoscopic posterior lumbar surgery. Int J Spine Surg. 2021;15:S6–10.
- Akbary K, Kim JS. Recent technical advancements of endoscopic spine surgery with disparate or disruptive technologies and patents. World Neurosurg. 2021;145:693–701.
- Hussain I, Apuzzo MLJ, Wang MY. Foundations in spinal endoscopy. World Neurosurg. 2022;160:125–31.
- Simpson AK, Lightsey HMt, Xiong GX, et al. Spinal endoscopy: evidence, techniques, global trends, and future projections. Spine J. 2022;22:64–74.
- Hussain I, Hofstetter CP, Wang MY. Innovations in spinal endoscopy. World Neurosurg. 2022;160:138–48.

- Chung AS, McKnight B, Wang JC. Scientific view on endoscopic spine surgery: can spinal endoscopy become a mainstream surgical tool? World Neurosurg. 2021;145:708–11.
- Qin R, Wu T, Liu H, et al. Minimally invasive versus traditional open transforaminal lumbar interbody fusion for the treatment of low-grade degenerative spondylolisthesis: a retrospective study. Sci Rep. 2020;10:21851.
- Kanala RR, Yerragunta T, Yerramneni VK, et al. Minimally invasive transforaminal lumbar interbody fusion: Technical tips, learning curve, shortterm clinical outcome, and brief review. J Craniovertebr Junction Spine. 2021;12:387–92.
- Schnake KJ. TPLIF (decompression and TLIF) in degenerative spondylolisthesis L4/5. Eur Spine J. 2016;25(Suppl 2):272–3.
- Wu AM, Chen CH, Shen ZH, et al. The outcomes of minimally invasive versus open posterior approach spinal fusion in treatment of lumbar spondylolisthesis: the current evidence from prospective comparative studies. Biomed Res Int. 2017;2017:8423638.
- Tieber F, Lewandrowski K-U. Technology advancements in spinal endoscopy for staged management of painful spine conditions. J Spine Surg. 2020;6:S19–28.
- Lewandrowski KU, Soriano-Sánchez JA, Zhang X, et al. Surgeon training and clinical implementation of spinal endoscopy in routine practice: results of a global survey. J Spine Surg. 2020;6:S237–48.
- Taylor H, McGregor AH, Medhi-Zadeh S, et al. The impact of self-retaining retractors on the paraspinal muscles during posterior spinal surgery. Spine (Phila Pa 1976). 2002;27:2758–62.
- Lee CW, Yoon KJ, Jun JH. Percutaneous endoscopic laminotomy with flavectomy by uniportal, unilateral approach for the lumbar canal or lateral recess stenosis. World Neurosurg. 2018;113:e129–37.
- Li H, Jiang C, Mu X, et al. Comparison of MED and PELD in the treatment of adolescent lumbar disc herniation: a 5-year retrospective follow-up. World Neurosurg. 2018;112:e255–60.
- Li M, Yang H, Yang Q. Full-endoscopic technique discectomy versus microendoscopic discectomy for the surgical treatment of lumbar disc herniation. Pain Physician. 2015;18:359–63.
- Chen Z, Zhang L, Dong J, et al. Percutaneous transforaminal endoscopic discectomy compared with microendoscopic discectomy for lumbar disc herniation: 1-year results of an ongoing randomized controlled trial. J Neurosurg Spine. 2018;28:300–10.
- Yu P, Zan P, Zhang X, et al. Comparison of percutaneous transforaminal endoscopic discectomy and microendoscopic discectomy for the surgical management of symptomatic lumbar disc herniation: a multicenter retrospective cohort study with a minimum of 2 years' follow-up. Pain Physician. 2021;24:E117–25.
- Merter A, Karaeminogullari O, Shibayama M. Comparison of radiation exposure among 3 different endoscopic diskectomy techniques for lumbar disk herniation. World Neurosurg. 2020;139:e572–9.
- Thomé C, Zevgaridis D, Leheta O, et al. Outcome after less-invasive decompression of lumbar spinal stenosis: a randomized comparison of unilateral laminotomy, bilateral laminotomy, and laminectomy. J Neurosurg Spine. 2005;3:129–41.
- Komp M, Hahn P, Oezdemir S, et al. Bilateral spinal decompression of lumbar central stenosis with the full-endoscopic interlaminar versus microsurgical laminotomy technique: a prospective, randomized, controlled study. Pain Physician. 2015;18:61–70.

# Publisher's Note

Springer Nature remains neutral with regard to jurisdictional claims in published maps and institutional affiliations.