## **Open Access**

## Correction to: Treatment of cam-type femoroacetabular impingement using anterolateral mini-open and arthroscopic osteochondroplasty



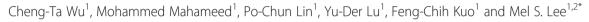

## Correction to: J. Orthop Surg Res https://doi.org/10.1186/s13018-019-1257-z

In the original publication of this article [1], the first name of the 5th author is wrong.

The correct name should be Feng-Chih Kuo. The original article has been corrected.

Published online: 08 August 2019

## Reference

 Wu CT, et al. Treatment of cam-type femoroacetabular impingement using anterolateral mini-open and arthroscopic osteochondroplasty. J Orthop Surg Res. 2019;14:222. https://doi.org/10.1186/s13018-019-1257-z.

\* Correspondence: bone@doctor.com

<sup>1</sup>Department of Orthopaedic Surgery, Kaohsiung Chang Gung Memorial Hospital, Kaohsiung, Taiwan

<sup>2</sup>Chang Gung University, College of Medicine, 123, Ta Pei Road, Niao Sung District, Kaohsiung, Taiwan



© The Author(s). 2019 **Open Access** This article is distributed under the terms of the Creative Commons Attribution 4.0 International License (http://creativecommons.org/licenses/by/4.0/), which permits unrestricted use, distribution, and reproduction in any medium, provided you give appropriate credit to the original author(s) and the source, provide a link to the Creative Commons license, and indicate if changes were made. The Creative Commons Public Domain Dedication waiver (http://creativecommons.org/publicdomain/zero/1.0/) applies to the data made available in this article, unless otherwise stated.

